


PATIENT PRESENTING CLINICAL SIGNS

PATIENT
 Summer Sawyer
 History: GI signs.
SPECIES
 Feline
 Physical Examination: N/A.
 Urinalysis: N/A.
 CBC: N/A.
BREED
 DSH
 Serum Biochemistry: N/A.
 Radiographic Findings: N/A.

SEX

FS

Age

9 years

ULTRASONOGRAPHIC EXAMINATION OF THE ABDOMEN
Urinary System

Full urinary bladder with a normal thickness and appearance of the wall. Moderate amount of hyperechoic floating sediment. No uroliths evident.

WEIGHT

10 #

Normal trigone area, proximal urethra, and iliac blood vessels.

Normal iliac lymph nodes. Ureters not visualized.

INTERPRETED BY

Remo Lobetti, BVSc,
 MMedVet (Med), PhD, Dipl.
 ECVIM

Normal renal size (left 3.7, right 4.3 cm), echogenic appearance, cortico-medullary differentiation, pelvis and capsule.

Reproductive System

N/A.

IMAGING PERFORMED BY

Sonya Myers, DVM

Adrenal Glands

Normal shape, echogenic appearance, size, and position. Left 0.4 cm, right 0.31 cm.

HOSPITAL NAME

Oviedo Veterinary Care and
 Emergency

Spleen

Normal size (0.8 cm) and echogenic appearance. Smooth homogenous parenchyma, regular curvilinear capsule, and normal vasculature. No evidence of inflammatory, neoplastic, infarction, or infiltrative changes noted.

REFERRING VET

Dr Jones

Liver

Normal size, echogenic appearance, portal markings, and regular curvilinear capsule. No nodules or masses evident. Full gall bladder containing normal anechoic bile. Normal thickness and appearance of the gall bladder wall. Normal bile duct (0.3 cm).

INVOICE

303184

Gastrointestinal
DATE

8/10/22

Fluid distended stomach with normal appearance and thickness of the wall. Mottled echogenic irregular mass (1 x 1.9 cm) mass in the proximal jejunum. Fluid distended intestine proximal to the obstruction and an empty appearance of the intestine distal to the mass. Normal appearance of the duodenum, rest of the small intestine, ileo-cecal junction, and colon with no loss of layering, normal wall thickness (jejunum 0.24 cm) and peristaltic activity, and no distension of the lumen.

**PATIENT** *Pancreas*

Summer Sawyer

Normal size (right 0.8 cm) and echogenic appearance. Regular capsule. Normal echogenic appearance of the mesentery and fat surrounding the pancreas.

SPECIES *Free Abdomen*

Feline

Normal mesenteric lymph nodes (1.1 cm).

BREED

DSH

Hyperechogenic appearance of the mesentery in the region of the intestinal mass.
No ascites.

SEX

FS

Primary Findings:

Age

9 years

- Obstructive small intestinal mass.
- Ascites.
- Mesenteric inflammation

WEIGHT

10 #

Secondary Findings:

- Urinary bladder sediment.

ULTRASONOGRAPHIC FINDINGS**INTERPRETED BY**

Remo Lobetti, BVSc,
MMedVet (Med), PhD, Dipl.
ECVIM

INTERPRETATION OF THE FINDINGS & FURTHER RECOMMENDATIONS

Etiologies for the intestinal mass would be neoplasia, granuloma, and focal perforation.

The mesenteric inflammation can be ascribed to the intestinal pathology.

IMAGING PERFORMED BY

Sonya Myers, DVM

Further assessment would be urinalysis, 3-view thoracic radiographs, and FNA cytology of the mass.

Specific therapy would be a laparotomy, which could be both diagnostic and therapeutic.

HOSPITAL NAME

Oviedo Veterinary Care and
Emergency

REFERRING VET

Dr Jones

INVOICE

303184

DATE

8/10/22



PATIENT

Summer Sawyer

SPECIES

Feline

BREED

DSH

SEX

FS

Age

9 years

WEIGHT

10 #

INTERPRETED BY

Remo Lobetti, BVSc,
 MMedVet (Med), PhD, Dipl.
 ECVIM

IMAGING PERFORMED BY

Sonya Myers, DVM

HOSPITAL NAME

Oviedo Veterinary Care and
 Emergency

REFERRING VET

Dr Jones

INVOICE

303184

DATE

8/10/22

IMAGES

Small intestinal mass





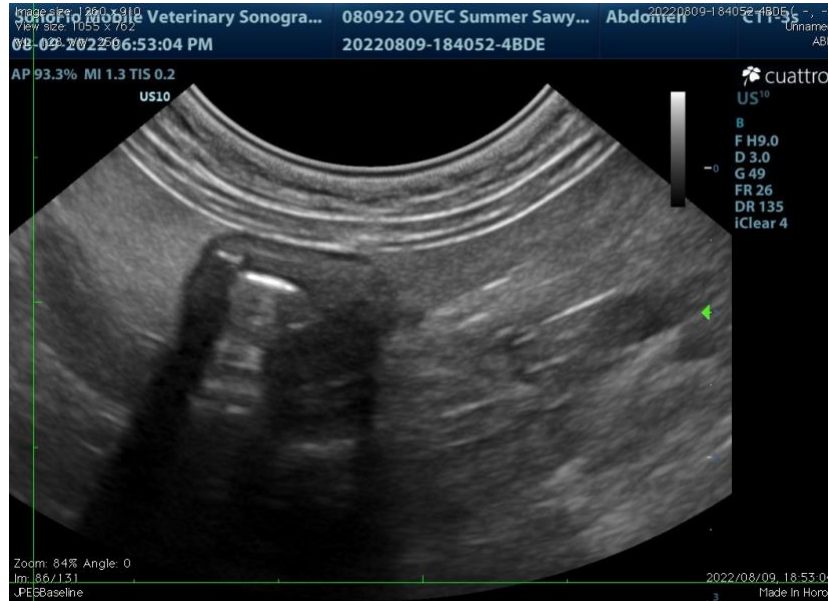

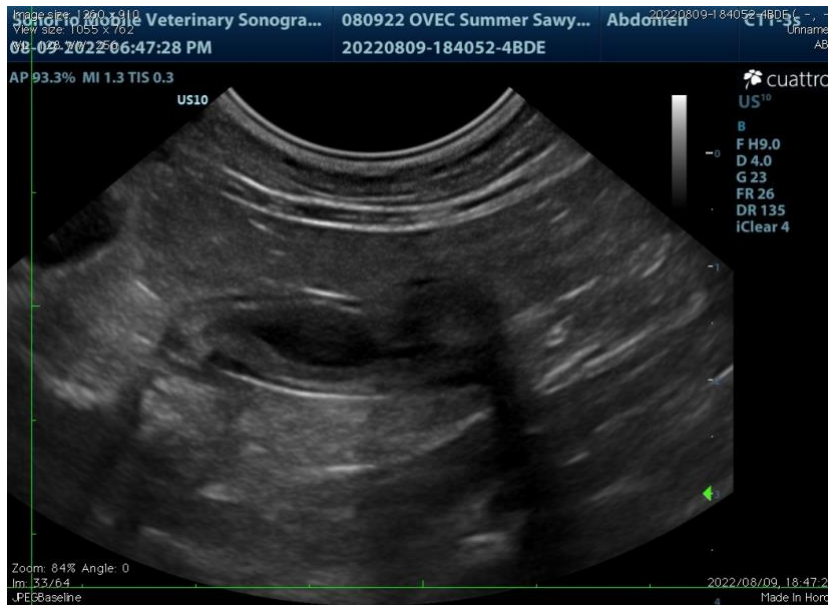

PATIENT Stomach

Summer Sawyer

SPECIES

Feline

BREED

DSH

SEX

FS

Age

9 years

WEIGHT

10 #

INTERPRETED BY

Remo Lobetti, BVSc,
 MMedVet (Med), PhD, Dipl.
 ECVIM

IMAGING PERFORMED BY

Sonya Myers, DVM

HOSPITAL NAME

Oviedo Veterinary Care and
 Emergency

REFERRING VET

Dr Jones



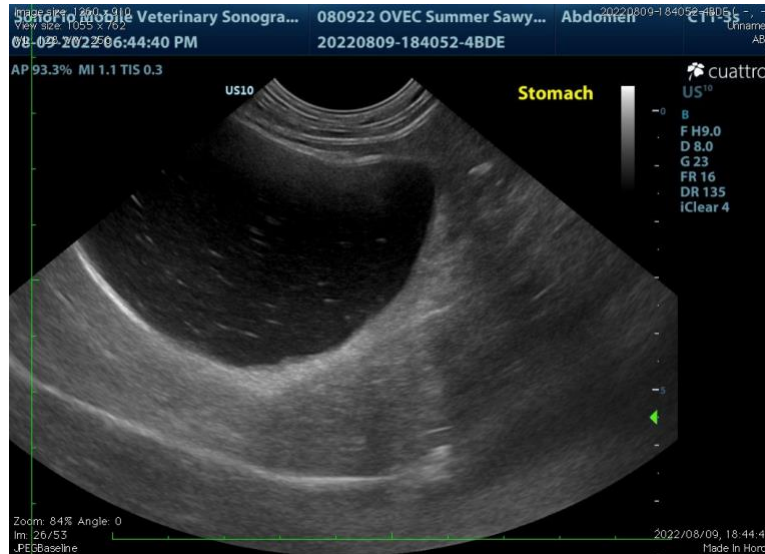

Duodenum



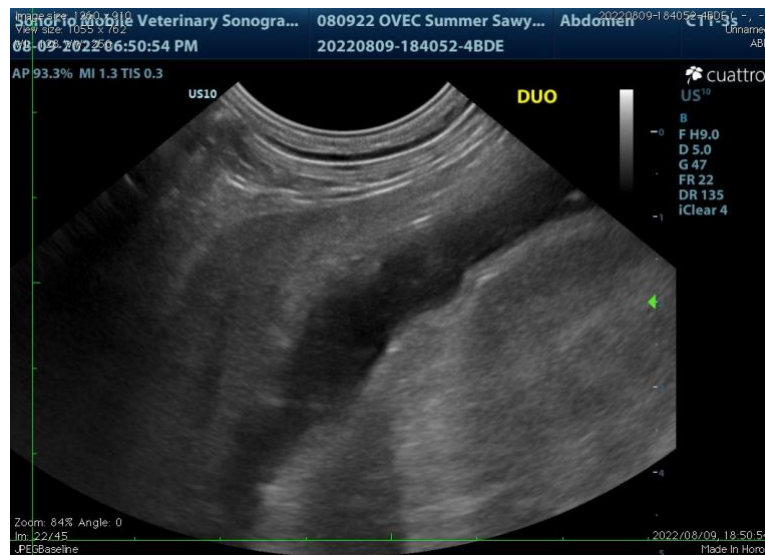

INVOICE

303184

DATE

8/10/22

The information and recommendations provided are based on the images presented by the referring veterinarian. No evaluation can be communicated regarding pathology that was not visible in the image/video clips provided.

Thank you for this referral. If the clinical or image interpretation does not parallel your findings or if I can be of any further assistance, please contact me.

Remo Lobetti, BVSc, MMedVet (Med), PhD, Dipl. ECVIM (Internal Medicine)
rlobetti@mweb.co.za